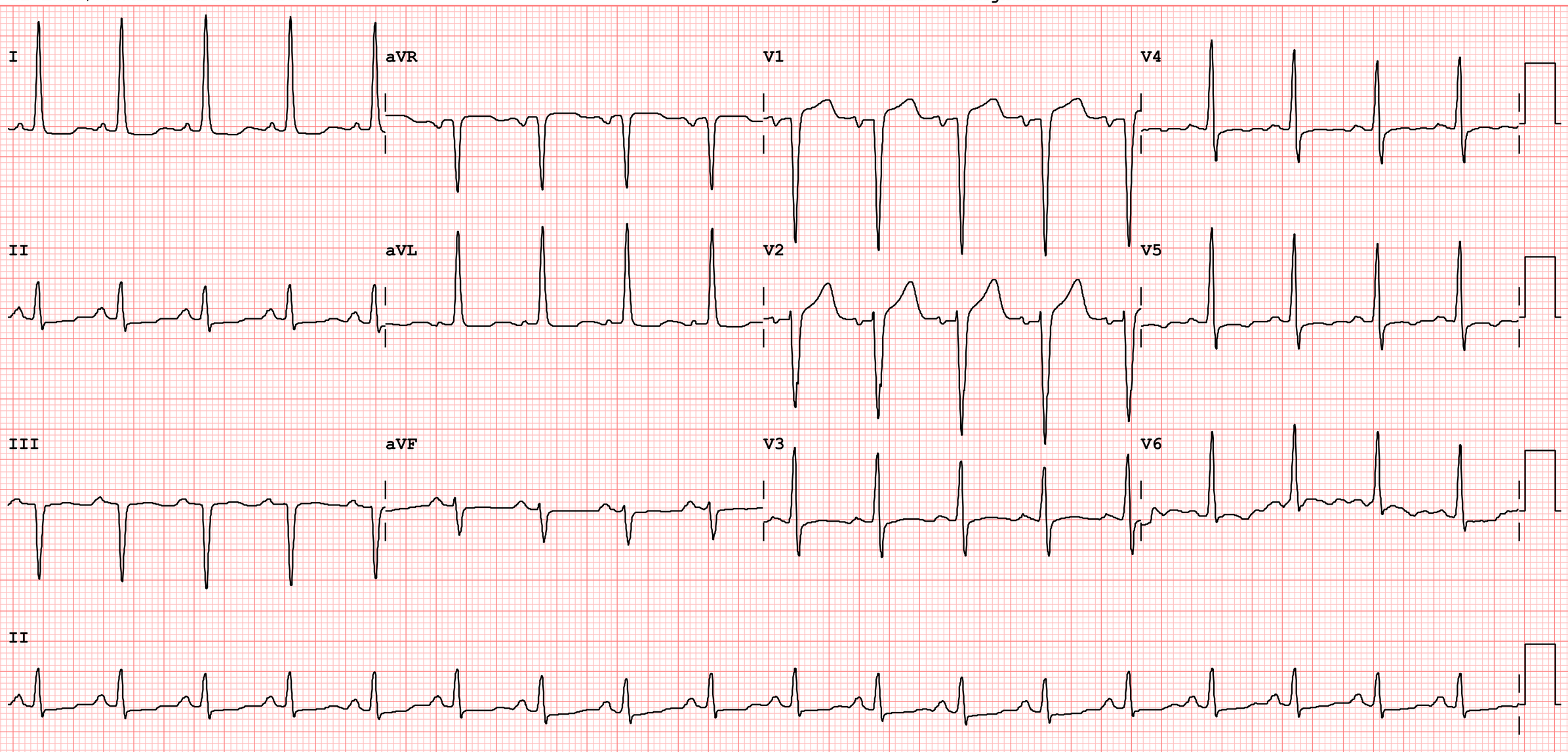
ANKAM SRINIVAS 03/12/2022 18:19:19

51 Years Male SRINIVASA HEART CENTRE,HNK,WGL.

Rate	108	. SINUS TACHYCARDIA.....rate> 99
RR	556	. PROBABLE LEFT ATRIAL ENLARGEMENT.....P >50mS, <-0.10mV V1
PR	155	. LVH WITH SECONDARY REPOLARIZATION ABNORMALITY.....multi-LVH criteria, abnrm ST-T
QRSD	95	. ANTERIOR ST ELEVATION, PROBABLY DUE TO LVH.....ST >0.20 mV in V1-V4 & LVH
QT	322	. BASELINE WANDER IN LEAD(S) V3
QTcB	432	
QTcF	392	
--AXIS--		
P	70	
QRS	-15	
T	173	

- ABNORMAL ECG -

12 Lead; Standard Placement Unconfirmed Diagnosis



Device: Speed: 25 mm/sec Limb: 10 mm/mV Chest: 10.0 mm/mV F 60~ 0.15-150 Hz 100B CL P?